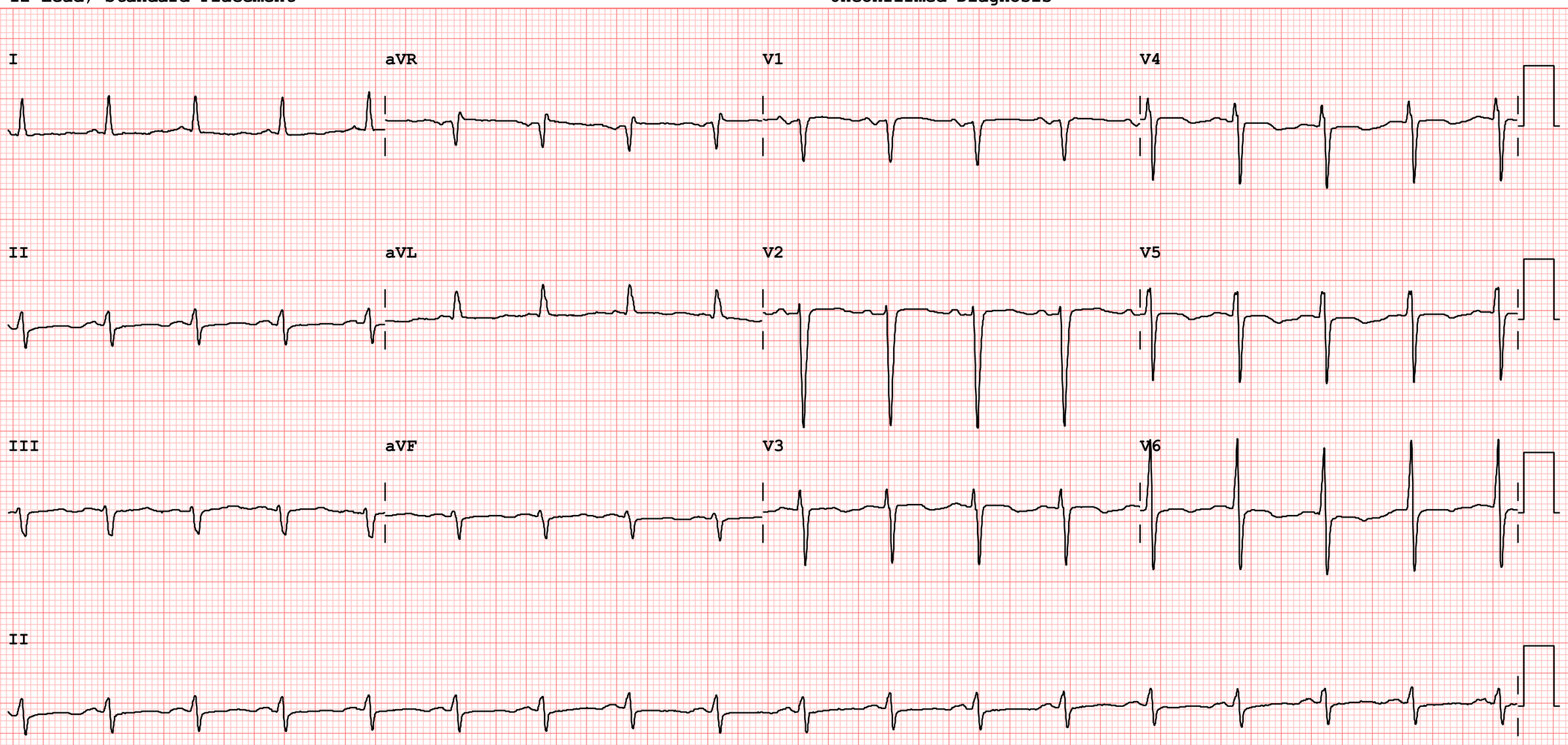
CHENGALA YELLAGOUD 21/06/2022 10:39:20

70 Years Male SRINIVASA HEART CENTRE,HNK,WGL.

Rate	104	. SINUS TACHYCARDIA.....rate> 99
RR	577	. BORDERLINE LEFT AXIS DEVIATION.....QRS axis (-15,-29)
PR	147	. ABNORMAL R-WAVE PROGRESSION, LATE TRANSITION.....QRS area<0 in V5/V6
QRSD	93	. NONSPECIFIC T ABNRM, ANTEROLATERAL LEADS.....T <-0.10mV, I aVL V2-V6
QT	368	. BORDERLINE PROLONGED QT INTERVAL.....QTc >475mS
QTcB	484	
QTcF	442	
--AXIS--		
P	58	
QRS	-26	
T	118	

- ABNORMAL ECG -

12 Lead; Standard Placement Unconfirmed Diagnosis



Device: Speed: 25 mm/sec Limb: 10 mm/mV Chest: 10.0 mm/mV F 60~ 0.15-150 Hz 100B CL P?